

EC GASTROENTEROLOGY AND DIGESTIVE SYSTEM

Case Series

Sarcina ventriculi Related Gastritis with Varying Clinical Presentation: A Report of Three Cases with Short Review

Chandan Chowdhuri¹, Pritinanda Mishra², Subash Chandra Samal³, Mohammed Imran Chouhan⁴ and Susama Patra^{5*}

¹Senior Resident, Department of Pathology and Lab Medicine, AIIMS, Bhubaneswar, India

²Additional Professor, Department of Pathology and Lab Medicine, AIIMS, Bhubaneswar, India

³Professor, Department of Gastroenterology AIIMS, Bhubaneswar, India

⁴Senior Resident, Department of Gastroenterology, AIIMS, Bhubaneswar, India

⁵Professor, Department of Pathology and Lab Medicine, AIIMS, Bhubaneswar, India

*Corresponding Author: Susama Patra, Professor and HOD, Department of Pathology and Lab Medicine, AIIMS, Bhubaneswar, India.

Received: June 27, 2022; Published: July 29, 2022

Abstract

Sarcina ventriculi, a Gram-positive organism, which has been reported in gastric specimens of patients with delayed gastric emptying, in most cases the organism was found incidentally or with mild gastrointestinal symptoms such as nausea. We report three cases of *S. ventriculi*, the second and third cases are of partial gastric outlet obstruction and the other case presented with post GJ status. Endoscopic biopsies was performed and the final histopathological examination revealed the presence of *S. ventriculi* organisms coexisting with *H. pylori* in the mucosal biopsies in two of our cases. *S. ventriculi*, association with life-threatening conditions like partial gastric outlet obstruction and emphysematous gastritis, requires identification and documentation of this organism in the final histopathological report as the patient may need further workup.

Keywords: Gastric Outlet Obstruction; Sarcina ventriculi; Emphysematous Gastritis

Introduction

Sarcina ventriculi, a gram-positive, non-motile, anaerobic coccus was first described by Goodsir J. way back in 1842 [1]. It is mainly found in soil and tolerant to the acidic environment of the stomach and grows via the fermentation of carbohydrates. Patients infected with Sarcina, often presented with an acidic, frothy vomitus [2]. As the organism has a peculiar arrangement of tetrads or octets, and usually seen on the surface of the mucosa, they can be identified on light microscopy. It has a thick fibrous wall predominantly composed of cellulose [3]. Extensive review by Gasper., et al. [2] over a period of fifteen years (2000-2015) documented 22 cases of Sarcina, across globally. The first case from India was reported by Louis., et al. [4] in the gastric mucosa. Followed by successive reports from gastric aspirate [5], duodenal biopsy [6] and lung resection [7] which were documented in India, surprisingly from the same institute. Till date, 32 cases of Sarcina have been reported. The purpose of this article is to highlight our three cases of Sarcina and two cases coexisted with H. pylori and to present a short review of cases reported after 2017. To the best of our knowledge, our cases represents the second case of Sarcina organisms co existing with H pylori.

Clinical Details

Case 1

Twenty-eight years young male with post gastro-jejunostomy (GJ) status (13 years back) presented with anasarca, postprandial abdominal discomfort, and intermittent vomiting for one year. On examination, he was thin built and had pallor, clubbing, ascites, and pedal edema. Investigation showed microcytic hypochromic anemia, and hypoproteinemia (total protein-3.8 g/dl, albumin-1.0 g/dl). Liver, renal and thyroid function tests were within normal limits. CECT showed ascites and pleural effusion. UGI endoscopy showed post GJ status, gastric stasis, antral patchy erythema, abnormal proximal body mucosa, duodenal pseudo diverticula, hiatus hernia and severe reflux esophagitis. Biopsies were taken from both the loops of jejunum, antrum and body mucosa. *Sarcina ventriculi* were seen in all the sites including jejunum. Histopathology from jejunal mucosa showed marked edema, focal clubbing of villi, intercellular widening, edema and mild lymphoplasmacytic inflammation with lymphoid follicle formation. The organisms were noted as cell packet with rounded basophilic bodies and lateral moulding in the intervillous space (Figure 1a). Antrum showed co-existence of *H. pylori and Sarcina*. The latter is seen in the surface as well as within the superficial lamina propria (Figure 1b, arrow).

Case 2

The second case is a 50 years male who underwent upper GI endoscopy following a history of recurrent vomiting for last one month. Endoscopy showed antral and incisural superficial ulcers, scarring, deformed antrum with narrowing of pyloroduodenal complex. Histopathology of mucosal biopsies from multiple sites (antrum, incisura and body) revealed *H. pylori* associated chronic pangastritis with moderate activity and focal intestinal metaplasia in the incisura. *Sarcina Ventriculi* were seen on the surface as cell packets in the body mucosa. There were no dysplasia or malignancy (Figure 1c).

Case 3

Third case is a 53 years male who underwent upper GI endoscopy following a history of recurrent vomiting for last one month. Endoscopy showed ulcerated growth in pre-pyloric area with significant pyloric stenosis. Biopsies were taken from the antrum which showed superficial ulceration, covered by acute inflammatory exudate containing colonies of *Sarcina Ventriculi*. The organisms were noted as cell packets with similar morphology (Figure 1d and 1e). Adjoining mucosa was polypoidal with foveolar hyperplasia with few glands showing mild to moderate dysplasia. However, an in-situ or invasive carcinoma was not seen. There was focal fibroblastic proliferation and submucosal extension suggesting healed ulcer.

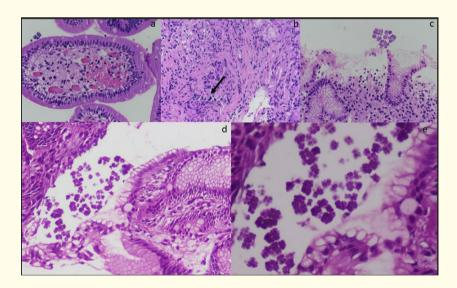

Figure 1: a: Sarcina ventriculi in the intervillous spaces of jejunum, H&E 400X. b: Sarcina ventriculi in the lamina propria (arrow), H&E 100X. c: Sarcina ventriculi in tetrads in gastric antrum, H&E 100X. d: Mucosal ulceration with colonies of Sarcina ventriculi, H&E 100X. e:

Sarcina ventriculi, H&E 200X.

Discussion

Since their first isolation in humans, many observers have considered *Sarcina* as pathogenic and others have suggested them as natural habitat. *Sarcina* is commonly found in stomach due to delayed gastric emptying from pathologic conditions such as diabetic gastroparesis, gastric surgeries, pyloric stenosis or an obstructing mass. *S. ventriculi* thrives and multiplies rapidly in the acidic pH of the stomach. In the gastrointestinal tract, stomach is the most common site of involvement (85%) followed by esophagus (10%) and duodenum (5%) [2]. Our case 1 showed *Sarcina* infestation in the jejunum, probably because of close proximity of jejunal loop to the distal stomach in a post

gastrojejunostomy patient. *Sarcina* is known for surface infestation, but our case is a bit different due to its presence in the lamina propria indicating its invasive nature. Our experience with respect to these cases emphasizes that *Sarcina* infestation is not because of natural habitat, rather a pathogen. We speculate that these organisms are present in more cases of active gastritis than are currently documented and that increased awareness will lead to greater recognition.

We encountered only 3 cases of *Sarcina*, out of 1214 endoscopic mucosal biopsies received during the last one year by the department of anatomical pathology, incidence being 0.2% in the local population. Sauter., *et al.* identified the concurrent presence of *H pylori and S ventriculi* [8]. Other coinfections that can co exist are *Candida*, giardia, hepatitis A and C [5,6,9]. Two of our cases (case 1 and 2) show *H. pylori* infestation along with *Sarcina*. *H pylori* and Hepatitis A coinfections can be related to the existing environmental conditions [2].

Sarcina, often is mistaken as a vegetable matter due to its birefringent cellulose coating [10]. The tetrad arrangement can be seen in Micrococcus species, which is also a gram-positive coccus that occurs in tetrads or packets. However, Micrococcus species are considerably smaller than the Sarcina and it tends to form tightly packed clusters [3]. In addition, Micrococcus is aerobic and does not form spores. Other differential diagnosis for S ventriculi are Sarcina maxima and Staphylococcus species. S. maxima does not have the thick extracellular layer and Staphylococcus is smaller in size and is arranged in characteristic grapelike clusters unlike the tetrad form seen in Sarcina species [11].

We have reviewed additional 10 cases [12-18] of *Sarcina* reported from 2017 to 2019 after a thorough literature search and found a slightly female preponderance (M:F = 3:7), contrary to our cases where all the three cases were male patients. Clinical profile and pathological features of patients with *Sarcina* infection reported from 2017 - 2019 are summarized in table 1. All patients had a history of prior gastrointestinal surgery except one. To note Zare., *et al.* [13], Dey., *et al.* [15], Aggarwal., *et al.* [16] and Shetty., *et al.* [17] identified organisms on cytology smears. They reported from transgastric endoscopic aspirates of pyloric stricture, sputum cytology, gastric brush cytology and esophageal brushings respectively. In addition, Aggarwal., *et al.* also documented the yeast forms of candida coincidentally with *Sarcina* on cytology [16]. It is important to identify this organism both in aspirates or in mucosal biopsies with good H&E stained section, as the presence of *Sarcina* may herald an underlying gastric pathology.

Authors, year ref	Case	Age(yrs), Sex	Clinical History	Endoscopic finding	Pathological Findings
Propst., et al. 2019 [12]	1	8/M	Pyloric stenosis undergone pyloromyotomy	Friable mucosa in the esophagus with white patches and sloughing	Sarcina organisms seen in midesophagus with ulceration
	2	55/M	Esophagectomy for mod diff adenocarcinoma	Large amount of retained food material and focal erythema at the anastomotic site	Acute esophagitis with Sarcina organisms found in neo-esophagus site
	3	65/F	GERD on PPI with H/O fundoplication	Retention of solid food material in the body of the stomach	Mild chronic gastritis and su- perficial <i>Sarcina</i> organisms
Zare., et al. 2019 [13]	1	69/M	Delayed gastric emptying, type 2 diabetes mellitus	Linear esophagitis, pylorus obstruction with hypertrophic inflammatory tissue, and a large amount of retained food and fluid in the stomach	FNA from pyloric stricture, showed acute and chronic inflammation with scattered macrophages and numerous <i>Sarcina</i> organisms
Singh., et al. 2019 [14]	1	86/F	Hypertension and type 2 diabetes mellitus	Not mentioned	Emphysematous gastritis in the presence of bacterial overgrowth by <i>S. ventriculi</i>
Dey., et al. 2019 [15]	1	52/F	Type 2 diabetes mellitus with pulmonary tubercu- losis	Not mentioned	Sputum smears showed acid fast bacilli along with <i>Sarcina</i> .
Aggarwal., et al. 2018 [16]	1	45/F	Abdominal discomfort and vomiting with GOO	Edematous distal antrum causing luminal narrowing of pyloric channel	Gastric brush cytology revealed colonies of <i>Sarcina</i> and yeast forms of Candida
Shetty., et al. 2018 [17]	1	48/F	Epigastric pain and vomit- ing	Esophagitis	Mucosal brushing of the esophagus showed Sarcina.
Meij., <i>et al</i> . 2017 [18]	1	12/F	H. pylori-associated gastri- tis, successfully eradicated with triple therapy	Severe, erosive esophagitis, antral and corporal gastritis was observed, next to two circular antral ulcers	Severe ulcerative esophagitis and gastritis, presence of <i>Sarci-</i> <i>na ventriculi</i> in the gastric and esophageal mucous surface
	2	15/F	Neurological impairment and epilepsy due to intra- cranial hemorrhage from cerebral AVM	Diffuse erosive gastritis and a large gastric circular ulcer with a diameter of 10 mm at the gastro- esophageal junction	Active gastritis with the presence of <i>S. ventriculi</i>

Table 1: Clinical profile and pathological features of patients with Sarcina infection reported from 2017-2019. **Abbreviations:** GERD: Gastroesophageal Reflux; PPI: Proton Pump Inhibitors; FNA: Fine Needle

Aspiration; GOO: Gastric Outlet Obstruction; AVM: Arteriovenous Malformation.

Bibliography

- 1. Goodsir J. "XXIII: history of a case in which a fluid periodically ejected from the stomach contained vegetable organisms of an undescribed form". *Journal of Natural History* 11 (1843): 125-126.
- 2. Gaspar BL. "The significance of Sarcina in routine surgical pathology practice". APMIS 124 (2016): 436-443.
- 3. Lam-Himlin D., *et al.* "Sarcina organisms in the gastrointestinal tract: a clinicopathologic and molecular study". *The American Journal of Surgical Pathology* 35 (2011): 1700-1705.
- 4. Louis GB., et al. "Sarcina infection". BMJ Case Reports (2014).
- 5. Kumar M., et al. "Co-infection of Sarcina and Giardia in a child". Oxford Medical Case Reports (2014): 118-119.
- 6. Bhagat P., *et al.* "A rare association of Sarcina with gastric adenocarcinoma diagnosed on fine-needle aspiration". *Journal of Cytology* 32 (2015): 50-52.
- 7. Chougule A., *et al.* "Pulmonary Gangrene Due to Rhizopus spp., Staphylococcus aureus, Klebsiella pneumonia and Probable Sarcina Organisms". *Mycopathologia* 180 (2015): 131-136.
- 8. Sauter JL., et al. "Coexistence of Sarcina organisms and Helicobacter pylori gastritis/duodenitis in pediatric siblings". Journal of Clinical and Anatomic Pathology 1 (2013): 1-3.
- 9. Laass MW., et al. "Emphysematous gastritis caused by Sarcina ventriculi". Gastrointestinal Endoscopy 72 (2010): 1101-1103.
- 10. Haroon Al Rasheed., *et al.* "Sarcina ventriculi: Review of the Literature". *Archives of Pathology and Laboratory Medicine* 140 (2016): 1441-1445.
- 11. Ananthanaryan R and Paniker CKJ. "Staphylococcus". In: Textbook of Microbiology. 6th edition. Hyderabad, India: Orient Longman (2002): 178.
- 12. Propst R., et al. "Sarcina Organisms in the Upper Gastrointestinal Tract: A Report of 3 Cases with Varying Presentations". *International Journal of Surgical Pathology* 28 (2020): 206-209.
- 13. Zare SY., et al. "A rare case of Sarcina ventriculi diagnosed on fine-needle aspiration". Diagnostic Cytopathology 47 (2019): 1079-1081.
- 14. Singh K. "Emphysematous Gastritis Associated with Sarcina ventriculi". Case Reports in Gastroenterology 13 (2019): 207-213.
- 15. Dey B., et al. "Sarcina in Sputum Cytology in a Patient of Pulmonary Tuberculosis". Journal of Cytology 36 (2019): 219-221.
- 16. Aggarwal S., *et al.* "Coinfection of Sarcina ventriculi and Candida in a patient of gastric outlet obstruction: An overloaded pyloric antrum". *Diagnostic Cytopathology* 46 (2018): 876-878.
- 17. Shetty NU., et al. "First documented case of Sarcina in esophageal brushing cytology". Diagnostic Cytopathology 46 (2018): 886-887.
- 18. Tim GJ De Meij., et al. "Budding Ulcerative Gastritis and Esophagitis in Two Children with Sarcina ventriculi Infection". Frontiers in Medicine 4 (2017): 145.

Volume 9 Issue 8 August 2022 ©All rights reserved by Susama Patra., et al.