

Ipilimumab-Induced Colitis with Colon Ulcers

Monjur Ahmed^{1*}, Bolin Niu¹ and Jeffrey Baliff²

¹Division of Gastroenterology and Hepatology, Department of Internal Medicine, Thomas Jefferson University, Philadelphia, USA ²Department of Pathology, Anatomy and Cell Biology, Thomas Jefferson University, Philadelphia, USA

*Corresponding Author: Monjur Ahmed, Division of Gastroenterology and Hepatology, Department of Internal Medicine, Thomas Jefferson University, Philadelphia, PA, USA.

Received: February 20, 2017; Published: February 23, 2017

A 69-year-old white male presented with bloody diarrhea and proctalgia after receiving two doses of Ipilimumab for his melanoma of the right arm, metastatic to lungs. His colonoscopy showed (Figure 1) mucosal friability and multiple punched out ulcers throughout the colon from rectum to cecum. Random colon mucosal and ulcer biopsies showed (Figure 2) markedly increased lamina propria and submucosal inflammation with apthous ulcer formation and acute cryptitis (H&E, 40x). Immunohistochemical stains for CMV and HSV were negative. The clinical, endoscopic and histological findings were consistent with immune-mediated colitis with colon ulcers due to Ipilimumab.

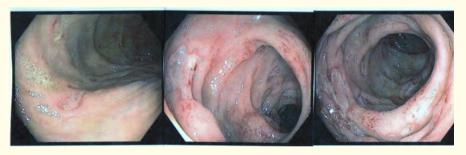

Figure 1

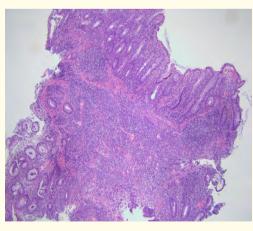

Figure 2

Citation: Monjur Ahmed., *et al.* "Ipilimumab-Induced Colitis with Colon Ulcers". *EC Gastroenterology and Digestive System* 2.2 (2017): 280-281.

Multiple colon ulcers are not uncommon in our clinical practice. There are a variety of causes which include inflammatory bowel disease, non-steroidal anti-inflammatory drugs, ischemic colitis, radiation colitis, stercoral ulcers, solitary rectal ulcer syndrome, infections due to cytomegalovirus, amebiasis and tuberculosis [1]. Colon ulcers have also been reported following administration of chemotherapy withbevacizumabfor the treatment of metastatic colon cancer [2]. Gastrointestinal vasculitis due to Behcet's disease and Churg-Strauss syndrome [3] can also lead to colon ulcers [4]. Ipilimumabis used for the treatment of metastatic melanoma [5]. It is an anti-cytotoxic Tlymphocyte-4 antigen (CTLA-4) monoclonal antibody. About 20% of patients may develop diarrhea. It has been associated with immune mediated colitis, enterocolitis and intestinal perforation [6]. The histologic features of ipilumumab associated colitis consist of three patterns: neutrophilic infiltrates only (46%), lymphocytic infiltrates only (15%), or mixed infiltrates (38%) [7]. Ipilimumab-induced colitis is characterized by endoscopic and histological findings similar to what is found in inflammatory bowel disease. Multiple colon ulcers as part of colitis has been shown in our case.

Bibliography

- 1. Nagar AB. "Isolated colonic ulcers: Diagnosis and management". Current Gastroenterology Reports 9.5 (2007): 422-428.
- 2. Tol J., *et al.* "Gastrointestinal ulceration as a possible side effect of bevacizumab which may herald perforation". *Investigational New Drugs* 26.4 (2008): 393-397.
- 3. Kim JH., *et al.* "Colitis in Behçet's disease: characteristics on double-contrast barium enema examination in 20 patients". *Abdominal Imaging* 19.2 (1994):132-136.
- 4. Lin TL., *et al.* "Multiple colonic ulcers caused by Churg-Strauss syndrome in a 15-year-old girl". *Clinical Rheumatology* 20.5 (2001): 362-364.
- 5. De Felice KM., et al. "Ipilimumab-induced colitis in patients with metastatic melanoma". Melanoma Research 25.4 (2015): 321-327.
- 6. O'Connor A., *et al.* "Ipilimumab-induced colitis: experience from a tertiary referral center". *Therapeutic Advances in Gastroenterology* 9.4 (2016): 457-462.
- Cheng R., et al. "Ipilimumab-induced toxicities and the gastroenterologist". Journal of Gastroenterology and Hepatology 30.4 (2015): 657-666.

Volume 2 Issue 2 February 2017 © All rights reserved by Monjur Ahmed., *et al.* 281