

# EC EMERGENCY MEDICINE AND CRITICAL CARE

**Case Report** 

## Possible Acetaminophen Poisoning Complicated by Puerperal Sepsis

## Arop MD Kual\*

Anaesthesiologist, Francistown Academic Hospital, Francistown, Botswana

\*Corresponding Author: Arop MD Kual, Anaesthesiologist, Francistown Academic Hospital, Francistown, Botswana.

Received: September 27, 2021; Published: November 29, 2021

#### **Abstract**

Acetaminophen (paracetamol) toxicity is an important cause of morbidity and mortality worldwide. It is estimated that poisoning contributes to more than 1 million poisonings and up to half a million deaths each year, yet it is preventable and treatable.

Acetaminophen toxicity is the second most common cause of liver transplantation worldwide. However, studies concerning poisoning in Botswana are scant, although it has been reported that poisoning contributes 6.7% of the total injuries and is ranked third next to falls and automobile accidents among external causes of mortality.

This case report reviews the aetiology, evaluation, and treatment of acetaminophen overdose.

**Keywords:** Acetaminophen/Paracetamol Toxicity; Acetaminophen Overdose; Acute Liver Failure; N-Acetylcysteine; Liver Hepatotoxicity; Hepatic Encephalopathy; Liver Transplant

### Introduction

Acetaminophen (paracetamol) toxicity is a common medical emergency with serious morbidity and mortality worldwide [1].

In Botswana, the highest number of cases of poisoning are caused by acetaminophen if taken in excess of 10 - 15 gms [2]. Single or repeated doses totalling 10 - 15g or 150 mg/kg of acetaminophen taken within 24 hours may cause severe hepatotoxicity and, less frequently, acute kidney injury (AKI).

## Objective of the Study

The objectives of this paper are to:

- Review the pathophysiology of acetaminophen toxicity.
- Describe the four clinical stages of acetaminophen toxicity.
- Identify the treatment strategies for an alert patient who presents within an hour of overdose versus a patient who presents after two hours.

## **Case Report**

We describe a 25-year-old female referred to our hospital's intensive care unit (ICU) with suspected acetaminophen toxicity.

The patient had acute liver failure (ALF), acute kidney injury (AKI) with oliguria, incomplete abortion, underlying hydrocephalus managed with ventriculo-peritoneal shunt (VP shunt), blindness and depression.

The patient swallowed an unknown number of acetaminophen tablets a day before presentation as reported by the mother who additionally said the patient had episodes of headache and acetaminophen as an over counter medication was bought by a relative. The mother to the patient did not know how many tablets had been obtained and ingested. The tablet bottle was not brought to the hospital. The patient had been initially managed at the referring hospital for two days before transferred to our ICU.

The patient had severe hepatic dysfunction with elevated liver enzymes and altered sensorium consistent with hepatic encephalopathy. Serum aspartate aminotransferase (AST/SGOT) was initially 300 U/L (normal range: 10 - 34) while serum alanine transferase (ALT/SGPT) was not measured in the referring hospital. The patient had right upper quadrant tenderness on deep palpation with flapping tremors but there was no jaundice. She rapidly developed tachypnoea and respiratory distress with foaming from the mouth.

Upon arrival to our ICU, the patient's Glasgow Coma Scale (GCS) fell to 6/15, respiratory rate of 54 b/m, heart rate of 140 bpm, blood pressure fluctuating between 110-130/40-60 mmHg and saturation of 90% on high flow oxygen. The GCS is the most common scoring system used to describe the level of consciousness in a person (Table 1).

A urinary catheter drained 100 ml of concentrated urine.

#### **Eye Opening Response**

- Spontaneous--open with blinking at baseline 4 points
- To verbal stimuli, command, speech 3 points
- To pain only (not applied to face) 2 points
- No response 1 point

#### Verbal Response

- Oriented 5 points
- Confused conversation, but able to answer questions 4 points
- Inappropriate words 3 points
- Incomprehensible speech 2 points
- No response 1 point

#### **Motor Response**

- Obeys commands for movement 6 points
- Purposeful movement to painful stimulus 5 points
- Withdraws in response to pain 4 points
- Flexion in response to pain (decorticate posturing) 3 points
- Extension response in response to pain (decerebrate posturing) 2 points.
- No response 1 point

Table 1: Glasgow Coma Scale (GCS).

A person's GCS score can range from 3 (completely unresponsive) to 15 (responsive). This score is used to guide immediate medical care.

In view of the respiratory distress and falling GCS, the patient was intubated and mechanically ventilated. The blood pressure dropped to 80/40 mmHg which did not respond to IV fluid therapy (2 litres of normal saline 0.9%). Adrenaline infusion was started followed by dopamine infusion, and N-acetylcysteine (NAC) administered after central venous cannulation of the right subclavian vein. The plasma level of acetaminophen could not be measured in our facility.

N-acetylcysteine (NAC) is an amino acid produced from L-cysteine that is used as a dietary supplement. It is utilized as an acetaminophen overdose antidote. It is thought to reduce DNA damage as an antioxidant. NAC is also used to support healthy immunological function and has liver-protective effects.

Table 2 and 3 show the values for the routine laboratory tests done.

Test	Laboratory result	Reference range
WBC	9.42 X 10 <sup>9</sup> /L	4000 - 11000
RBC	3.37 X 10 <sup>12</sup> /L	3.5 - 5.4
Hb	14.7 g/dL	11.5 - 16.5
PCV/ HCT	46.3 %	33 - 48
MCV	86.2 fL	83 - 99
МСН	27.4 pg	27 -31
Platelets	149 X 10 <sup>9</sup> /L	150 - 400
Neutrophils	7.27 X 10 <sup>9</sup> /L	2.0 - 7.5
Lympho- cytes	1.71 X 10 <sup>9</sup> /L	1.0 - 4.0
Monocytes	0.43 X 10 <sup>9</sup> /L	0.1 - 0.8
Eosinophils	0.00 X 10 <sup>9</sup> /L	0.0 - 0.4
Basophils	0.01 X 10 <sup>9</sup> /L	0.0 - 0.2

Table 2: Complete blood count.

Test (Serum)	Laboratory result	Reference range
Urea	8.48 mmol	2.0 - 7.0
Creatinine	283.3 umol/L	44 - 106
Sodium	150.3 mmol/L	135 - 145
Potassium	3.12 mmol/L	3.5 - 5.1
Chloride	116.4 mmol/L	95 - 108
Total bilirubin	164.2 umol/L	0.1 - 21.0
Aspartate transferase (AST)	1285 U/L	10 -34
Alanine transferase (ALT)	1100 U/L	11 - 41
Total protein	50.8 g/L	60 - 80
Albumen	21.7 g/L	15 - 55

Table 3: Serum urea, electrolytes, creatinine and liver transaminases.

The elevated serum creatinine suggests acute kidney injury and the high liver transaminases suggest severe liver damage. The patient also showed electrolytes imbalance of hyperchloraemia indicating the inability of her kidneys to regulate electrolytes due to dehydration and probably severe acute kidney injury. Prothrombin time done at the referring hospital revealed an elevated levels of 26.3000 sec. The INR (2.61) was raised above normal reference range. The patient was receiving anti-coagulant medications, clexane 40 mg was given subcutaneously daily as prophylaxis against deep venous thrombosis (DVT).

She remained critically ill, oliguric, tachycardic, hypotensive on high dose of vasopressor.

Ultrasonography of the abdomen revealed increased endometrial thickness and retained products of conception. A pelvic examination showed foul smelling discharge.

The patient presented with fever 39.4°C and hypotension 82/40 mm Hg, HR of 125 bpm, generalized malaise, and altered mentation suggesting sepsis. On arrival she was somnolent. She had a respiratory rate of 40 per minute, and a pulse oximetry of 92% on mechanical ventilation. Physical examination showed dry mucous membranes, tachycardia and regular rhythm, tachypnoea and normal pulmonary breath sounds. She was initially in pain as reported by the mother prior to her consumption of the unspecified number of acetaminophen tablets. We considered that acetaminophen poisoning might have been the leading primary insult, with sepsis complicating the picture.

Her urine and serum human chorionic gonadotrophin (HCG) were positive suggestive of a missed/incomplete abortion. Antibiotics (IV ceftriaxone 1g daily and IV infusion of metronidazole 500 mg three times daily) were prescribed with NAC 15g in 200 mls of Dextrose 5%. The gynaecologist was consulted who agreed with the likelihood of missed abortion.

The patient's condition deteriorated with falling blood pressure to 70/35 mmHg and oxygen desaturation < 90%. She was given one litre boluses of normal saline 0.9%, adrenaline 6 mcg/min (90 ml/hr) and dopamine infusions 50 mcg/kg/min but unfortunately, she died on day 3 after admission to the ICU. The relatives refused consent for post-mortem examination.

#### Discussion

#### Review of pathophysiology

Within 24 hours following an acetaminophen overdose, anorexia, nausea, and vomiting appear [3]. Hepatotoxicity may not show up in clinical tests for 4 to 6 days after ingestion when acetaminophen levels are no longer detectable Necrosis around the central vein is a common lesion.

The liver enlarges and becomes tender. The liver transaminases (AST and ALT) rise for up to two weeks before returning to normal. Transaminase levels above 1,000 IU/L reflect severe liver damage [4]. The Bilirubin levels are typically only moderately elevated. Hepatic clotting factor synthesis is reduced, and prothrombin time is prolonged. It has been recorded that disseminated intravascular coagulation (DIC) occurs in the presence of hepatic necrosis [5].

Acute kidney injury (AKI) caused by acetaminophen poisoning may occur alone or in combination with hepatic necrosis. Urine production varies between patients. Acute tubular necrosis can be distinguished from hepatorenal syndrome (HRS) and prerenal azotaemia based on urinary findings.

Urinary granular casts with or without haematuria or pyuria are common in ATN. Urine osmolality is usually similar to plasma osmolality, but urine sodium concentration is usually greater than 20 mmol/L. Urinary particles such as tubular epithelial cell casts and/or granular casts in the urine sediment are common, urinary sodium is low (less than 10 mmol/L), and osmolality is far higher than plasma osmolality in HRS and prerenal azotaemia.

As seen in our case, renal dysfunction also occurs alongside hepatic encephalopathy in serious overdoses, and may necessitate dialysis.

#### Stages of acetaminophen toxicity

The clinical course of acetaminophen toxicity is divided into four stages:

- During the first stage (30 min to 24 hours), the patient may be asymptomatic or may have emesis.
- In the second stage (18 hours to 72 hours), there may be emesis plus right upper quadrant pain and hypotension.

- In the third stage (72 hours to 96 hours), liver dysfunction is significant with renal failure, coagulopathies, metabolic acidosis, and encephalopathy. Gastrointestinal (GI) symptoms reappear, and death is most common at this stage.
- The fourth stage (4 days to 3 weeks) is marked by recovery.

#### Treatment of acetaminophen toxicity

An IV acetaminophen overdose is evaluated and treated similarly to an oral acetaminophen overdose. After ingestion, most emergency departments begin with gastrointestinal (GI) decontamination agents. If the patient is awake and presents within one hour of ingestion, oral activated charcoal is given. Acetaminophen is easily absorbed by activated charcoal.

If given within one hour of ingestion, or later if the ingestion contains an agent that delays gastric emptying or slows GI motility such as levodopa and nicotine, the activated charcoal may provide a major treatment advantage. After being medically approved, patients with acetaminophen concentrations below the "possible" line for hepatotoxicity on the Rumack-Matthew nomogram may be discharged.

The Rumack-Matthew nomogram (also known as the acetaminophen-toxicity nomogram, see figure 1) plots serum acetaminophen concentration against time after ingestion to predict potential liver toxicity and to help the clinician decide whether or not to treat with NAC. It's a logarithmic graph that starts 4 hours after ingestion, after absorption is thought to be possible [6].

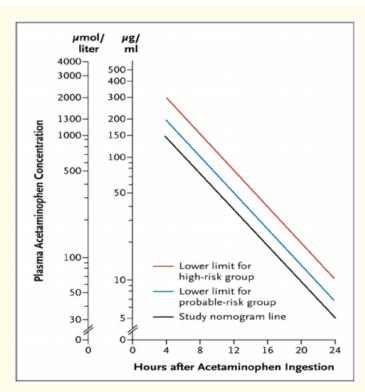

**Figure 1:** Rumack-Matthew nomogram published with permission New England Journal of Medicine 359(3):285-92 DOI:10.1056/NEJMct0708278 July 2008 PubMed.

This nomogram enables the treatment of acetaminophen overdose in a timely manner. A plasma and liver acetaminophen-protein (APAP) adduct levels of 140 - 150 mcg/mL at 4 hours after ingestion usually indicates that NAC treatment is needed. When given within 8 hours of an acute acetaminophen ingestion, NAC is nearly 100 percent hepatoprotective. NAC is safe to take orally and intravenously.

The following is the FDA-approved NAC (Mucomyst) oral administration regimen: To make a 5% solution, dilute the 20% solution 1:3 with cola, orange juice, or another soft drink. For a total treatment of 72 hours, use within 1 hour of preparation.

NAC (Acetadote) IV: The IV version of NAC (Acetadote) is also used in many emergency rooms to treat acetaminophen ingestion. If the patient is unable to tolerate oral NAC due to emesis that is resistant to antiemetics, the IV formulation of NAC is favoured [7].

For the loading dose, dilute 150 mg/kg (maximum 15g) in 200 mL of 5% dextrose in water (D5W) and infuse for 60 minutes. Dilute 50 mg/kg (maximum 5g) in D5W 500 mL for the second dose and infuse for 4 hours. Dilute 100 mg/kg (maximum 10g) in D5W 1,000 mL for the third dose and infuse for 16 hours to prevent fluid overload in patients weighing less than 40 kg and those who need dialysis.

Liver transplantation is the final resort in cases of serious hepatotoxicity that has progressed to liver failure.

#### Conclusion

Acetaminophen toxicity is a most common medical emergency that leads to morbidity and mortality around the world.

Following an acute overdose, severe toxicity may be mitigated or avoided with early diagnosis and prompt administration of NAC. Late presentation may lead to severe liver damage.

## **Bibliography**

- 1. Van Hoving D., et al. "The burden of intentional self-poisoning on a district-hospital public hospital in Cape Town, South Africa". African Journal of Emergency Medicine 8.3 (2018): 79-83.
- 2. Kasule M and Malangu N. "Profile of acute poisoning in three health districts of Botswana". *African Journal of Primary Health Care aand Family Medicine* 1 (2009): 10.
- 3. Hodgman MJ and Garrard AR. "A review of acetaminophen poisoning". Critical Care Clinics 28 (2012): 499-516.
- 4. Rumack BH and Matthew H. "Acetaminophen poisoning and toxicity". *Pediatrics* 55 (1975): 871-876.
- 5. Kramer J., et al. "The association of disseminated intravascular coagulation with specific diseases". Éditions Scientifiques et Médicales Elsevier SAS (2002): 576.
- 6. Dart RC., et al. "Acetaminophen poisoning: an evidence-based consensus guideline for out-of-hospital management". Clinical Toxicology 44 (2006): 1-18.
- 7. Kanter MZ. "Comparison of oral and i.v. acetylcysteine in the treatment of acetaminophen poisoning". *American Journal of Health-System Pharmacy* 63 (2006): 1821-1827.

Volume 5 Issue 12 December 2021 ©All rights reserved by Arop MD Kual.