

# Down Syndrome-An Insight to Dental Aspect- Case Report

## Ambarkova Vesna<sup>1\*</sup> and Manu Batra<sup>2</sup>

<sup>1</sup>Faculty of Dental Medicine, Department of Paediatric and Preventive Dentistry, University St. Cyril and Methodius, Skopje, Republic of Macedonia

²Senior Lecturer, Department of Public Health Dentistry, Surendera Dental College and Research Institute, Sri Ganganagar, Rajasthan, India

\*Corresponding Author: Ambarkova Vesna, Faculty of Dental Medicine, Department of Paediatric and Preventive Dentistry, University St. Cyril and Methodius, Skopje, Republic of Macedonia.

Received: July 28, 2017; Published: September 19, 2017

#### Abstract

Down's syndrome is the most common genetic cause of significant intellectual disability in the human population. It caused by the presence of all or a part of a third copy of chromosome 21. This article reports a case of Down syndrome in a 15year old male patient who reported to Department for Preventive and Pediatric Dentistry, University Dental Clinic Center Ss. Pantelejmon, Skopje.

Keywords: Down Syndrome; Mental Retardation; Chromosome 21 Trisomy

### Introduction

Down's syndrome is defined as a genetic disorder caused by the presence of all or a part of a third copy of chromosome 21. It was named after John Langdon Down, the British physician who described the syndrome in 1866. This syndrome is also known as Trisomy 21, named by Dr. Jecome Lejeune as a common chromosomal abnormality [1]. The incidence of Down syndrome rises with increasing maternal age. The features of Down syndrome can range from mild to severe. Usually, mental development and physical development are slower in people with Down syndrome [2,3].

In these patients, there is a strong predisposition to cardiovascular disease, seizures [4], leukemia [5,6], infections with hepatitis B virus (especially within institutionalized men) [7], upper respiratory tract infections [8], Alzheimer's disease [8], obesity [9], thyroid diseases [10], cardiac anomalies [11] and obstructive sleep apnea [12-14]. Disruption of the proteostasis network and accumulation of misfolded proteins occur as a result of an abnormality in the number of chromosome 21 [15]. Errors in protein homeostasis could contribute to the observed pathology and decreased cell viability in children with Down syndrome [16].

#### **Case Report**

A 15-year boy reported to the Department for preventive and pediatric dentistry, University Dental Clinic Center-Skopje with a complaint of toothache in right lower first molar tooth since 4 days. The family history revealed that he has two siblings, two sisters (9 and 18 year old) with no syndromic features.

On general examination, patient is short statured and mentally challenged. On extra oral examination patient had saddle nose deformity, midface hypoplasia with retruded maxila and protruded mandible. Intraorally, high arch palate was present. Macroglossia of the tongue was present.

A detailed clinical examination revealed typical features of Down syndrome. The orthopentomogram shows the presence of a periapical lesion in 46. The patient was not cooperative therefore endodontic treatment was ruled out and the extraction of the tooth was indicated.

An opening of the first right lower molar was performed using a high speed dental turbine with diamond bur drill in the enamel and with a Slow Speed Contra Angle handpiece and new steel bur in the dentine area. We applied the Solution Chlumsky (Sitisan, product from manufactory Galenika, Beograd) to calm the pain of the tooth in the patient. We sent him to the Oral Surgery Clinic to extract the tooth (46).

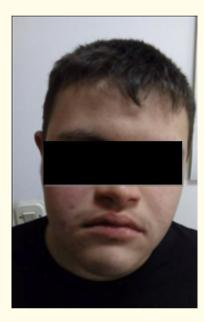

Frontal View

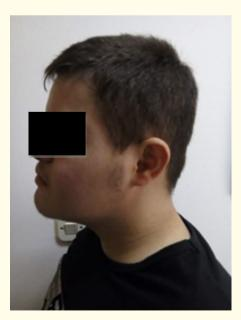

Left Profile View

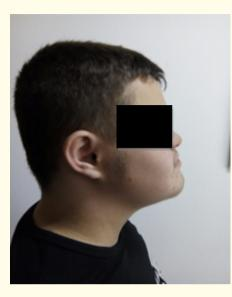

Right profile view

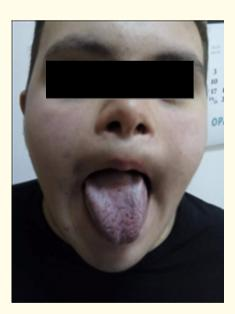

Tongue

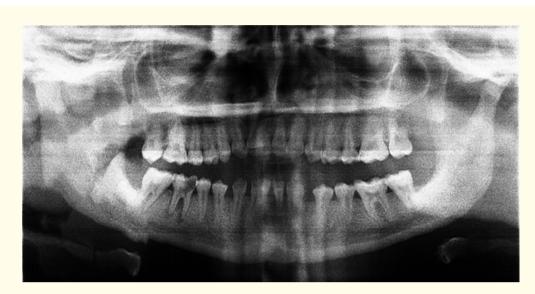

Orthopantomograph view

#### Discussion

The signs and symptoms of Down's syndrome are characterized by neotenization of brain and bodies. Management strategies such as Early childhood intervention, screening from common problems, medical treatment when indicated, a conductive family environment and vocational training can improve the overall development of children with Down's syndrome.

The changes in body of the children with Down syndrome are manifest trough the short stature, short legs and arms, slow skeletal maturation, poor muscle development, always with the presence of obesity, poorly developed male genitalia, short and wide neck, dry and rough skin, straight and smooth hair. The changes in the head and face are characterized by brachycephaly, microcephaly, undeveloped vertex bone (os parientale) of the skull that gives the appearance as if the back of the skull is flattened. Also nasal bones are hypoplastic, with flat nasal bridge. The combination of minor and major abnormalities characterize this syndrome that give typical phenotypic appearance of the head and face: hypertelorism, small and oblique eyes, spots on the iris, strabismus in 30% of patients, deformed and small ears. The limbs are short, the typical appearance of the hands with ruffle and short fingers and transverse crease on the palms present in about 80% of cases [17].

Open mouth with protrusion of the hypotonic and fissured tongue, macroglossia, hypoplastic upper jaw, short and hard palate, pseudoprogenic bite, delay eruption of the teeth [17], persistence of some deciduous tooth up to 15 years, the order of eruption of teeth is disturbed [18], hypodontia, microdontia, atypical form of dental crowns and taurodontism [19]. Also patients with Down syndrome can present periodontal disease, premature tooth loss, reduced salivary flow, crowding of teeth in both arches, and decreased occlusal vertical dimension. Increased frequency of periodontal disease, reduced incidence of dental caries [20], often spilling of saliva from the mouth. In these patients, cleft lip, cleft lip and palate or palate only occurs 3 times more often than in the general population. The findings by van der Linden MS., *et al.* showed that dental development in children with Down syndrome is similar to the development of control children and that a relationship exists between hypodontia and dental development [21,22].

For patients with mild mental impairment, Altintas NY., *et al.* in their case have suggested implant-retained overdentures with Locator attachment system [23].

Before starting of the implementation of the orthodontic treatment within the patients with Down syndrome, it is necessary to restore all decay teeth. If the patient is unable for clinical work, orthodontic treatment can be initiated with a mobile device [24], which usually carried extension of the upper jaw and, if necessary, " pull " of the front teeth due to the presence of the pseudoprogenia [25]. Treatment can be continued with a fixed appliance that compensates dental chains, regulates the placement of the teeth in the dental chains and adjust dental bite [26]. Miyazaki H., *et al.* describe orthodontic treatment in a patient with Down's syndrome with unilateral cleft lip and alveolus. After surgical intervention and further mental and physical growth of the patient, the orthodontic treatment was indicated with multi-bracket. Reverse occlusion was corrected by labial inclination of the incisors [27].

Fakhruddin KS., *et al.* from their clinical study involving 22 children with Down syndrome concluded that routine psychological (Tell-Show-Do) intervention along with visual distraction using video eyewear and use of CDS-IS (computerized delivery system-intrasulcular) system for anesthetic delivery is effective behavior management technique during invasive dental treatment [28].

Considering the great emotional, psychological and material goods that require such member of a family and the modest effects of the expensive therapy, enormous efforts to the prenatal diagnosis are invested nowadays [29-32]. Prenatal diagnosis of a mother who previously gave birth to a child with trisomy, and in women who give birth after the age of 35 years, significantly reduces the number of children born with the disease. However most of children with Down syndrome remain undetected prenatally.

Resently it's believed that with the analysis of certain ultrasonic parameters associated with the combination of determining  $\alpha$  fetalprotein, estriol and  $\beta$  HCG (beta-chorionic gonadotropin) in the mother's blood at the 14<sup>th</sup> week of pregnancy can be assign degrees of urgency to certain group of pregnant women with the increased risk of delivering a child with trisomy 21. Kochova and its associates [33] considered that this group should undergo prenatal diagnosis by amniocentesis. In this manner 75 - 80% of pregnancies with a Down syndrome fetus can be detected.

Adults with disabilities in Macedonia are employed at a significantly lower rate than adults without disabilities. The situation of the unemployed persons with disabilities is also similar in other countries of the world, even in the United States [34].

#### **Bibliography**

- Harshithaa N and Maragathavalli G. "Case Report Down's syndrome (Trisomy 21)". IOSR Journal of Dental and Medical Sciences 13.1 (2014): 03-04.
- 2. Regezi S. "Oral pathology. Clinical pathologic correlations, 1st edition". Philadelphia: Saunders, (1989): 450-51.
- 3. Vogel F and Motulsky AGO. "Human genetics, problems and approaches. 2<sup>nd</sup> edition". Springer-Verlag (1996): 59.
- Lefter S., et al. "Clinical and EEG features of seizures in adults with down syndrome". Journal of Clinical Neurophysiology 28.5 (2011): 469-473.
- 5. Schwartzman O., *et al.* "Suppressors and activators of JAK-STAT signaling at diagnosis and relapse of acute lymphoblastic leukemia in Down syndrome". *Proceedings of the National Academy of Sciences of the United States of America* 114.20 (2017): E4030-E4039.
- 6. Jastaniah W., *et al.* "Treatment results in children with myeloid leukemia of Down syndrome in Saudi Arabia: A multicenter SAPHOS leukemia group study". *Leukemia Research* 58 (2017): 48-54.
- 7. Percy ME., *et al.* "Relation between apolipoprotein E genotype, hepatitis B virus status, and thyroid status in a sample of older persons with Down syndrome". *American Journal of Medical Genetics Part A* 120A.2 (2003): 191-198.
- 8. Colvin KL and Yeager ME. "What people with Down Syndrome can teach us about cardiopulmonary disease". *European Respiratory Review* 26.143 (2017): 160098.

- 9. Dekker AD., *et al.* "Cerebrospinal fluid biomarkers for Alzheimer's disease in Down syndrome". *Alzheimer's and Dementia (Amst)* 8 (2017): 1-10.
- 10. Foerste T, et al. "Understanding the causes of obesity in children with trisomy 21: hyperphagia vs physical inactivity". Journal of Intellectual Disability Research 60.9 (2016): 856-864.
- 11. Aversa T., *et al.* "In children with autoimmune thyroid diseases the association with Down syndrome can modify the clustering of extra-thyroidal autoimmune disorders". *Journal of Pediatric Endocrinology and Metabolism* 29.9 (2016): 1041-1046.
- 12. Benhaourech S., *et al.* "Congenital heart disease and Down syndrome: various aspects of a confirmed association". *Cardiovascular Journal of Africa* 27.5 (2016): 287-290.
- Hill CM., et al. "Prevalence and predictors of obstructive sleep apnea in young children with Down syndrome". Sleep Medicine 27-28 (2016): 99-106.
- 14. Skotko BG., et al. "A predictive model for obstructive sleep apnea and Down syndrome". American Journal of Medical Genetics Part A 173.4 (2017): 889-896.
- 15. Aivazidis S., et al. "The burden of trisomy 21 disrupts the proteostasis network in Down syndrome". PLoS One 12.4 (2017): e0176307.
- 16. Ishihara K and Akiba S. "A Comprehensive Diverse '-omics' Approach to Better Understanding the Molecular Pathomechanisms of Down Syndrome". *Brain Sciences* 7.4 (2017): E44.
- Saghazadeh A., *et al.* "Systematic review and meta-analysis shows a specific micronutrient profile in people with Down Syndrome: Lower blood calcium, selenium and zinc, higher red blood cell copper and zinc, and higher salivary calcium and sodium". *PLoS One* 12.4 (2017): e0175437.
- Ondarza A., et al. "Sequence of eruption of deciduous dentition in a Chilean sample with Down's syndrome". Archives of Oral Biology 42.5 (1997): 401-406.
- Jara L., et al. "The sequence of eruption of the permanent dentition in a Chilean sample with Down's syndrome". Archives of Oral Biology 38.1 (1993): 85-89.
- Alpöz AR and Eronat C. "Taurodontism in children associated with trisomy 21 syndrome". *Journal of Clinical Pediatric Dentistry* 22.1 (1997): 37-39.
- Hashizume LN., et al. "Salivary secretory IgA concentration and dental caries in children with Down syndrome". Special Care Dentistry 37.3 (2017): 115-119.
- 22. van der Linden MS., *et al.* "Dental development in Down syndrome and healthy children: a comparative study using the Demirjian method". *Orthodontics and Craniofacial Research* 20.2 (2017): 65-70.
- 23. Altintas NY., *et al.* "Oral Rehabilitation with Implant-Retained Overdenture in a Patient with Down Syndrome". *Journal of Prosthodontics* (2017).
- 24. Alqahtani NM., *et al.* "Prosthodontic Rehabilitation for a Patient with Down Syndrome: A Clinical Report". *Journal of Prosthodontics* (2017).
- Andersson EM., et al. "Malocclusion and the need for orthodontic treatment in 8-year-old children with Down syndrome: a crosssectional population-based study". Special Care Dentistry 36.4 (2016): 194-200.
- Rey D., et al. "Modified Alt-RAMEC treatment of Class III malocclusion in young patients with Down syndrome". Journal of Clinical Orthodontics 49.2 (2015): 113-120.

- 27. Miyazaki H., *et al.* "Orthodontic treatment in Down's syndrome patient with unilateral cleft lip and alveolus". *Bulletin of Tokyo Dental College* 55.4 (2014): 199-206.
- 28. Fakhruddin KS., *et al.* "Effectiveness of audiovisual distraction with computerized delivery of anesthesia during the placement of stainless steel crowns in children with Down syndrome". *European Journal of Dentistry* 11.1 (2017): 1-5.
- 29. Gilboa Y. "Second-Trimester Ultrasound for Adjusting Patient's Risk for Down Syndrome". *The Israel Medicine Association Journal* 19.1 (2017): 55-56.
- 30. Spaggiari E., *et al.* "Impact on spina bifida screening of shifting prenatal Down syndrome maternal serum screening from the second trimester to the first". *Prenatal Diagnosis* 37.7 (2017): 673-679.
- 31. Oxenford K., *et al.* "Development and evaluation of training resources to prepare health professionals for counselling pregnant women about non-invasive prenatal testing for Down syndrome: a mixed methods study". *BMC Pregnancy Childbirth* 17.1 (2017): 132.
- Guseh SH., et al. "Antepartum management and obstetric outcomes among pregnancies with Down syndrome from diagnosis to delivery". Prenatal Diagnosis 37.7 (2017): 640-646.
- 33. Kochova M., et al. "Medical Genetics". University Ss. Cyril and Methodius, Faculty of Medicine, Skopje (2013).
- Bush KL and Tassé MJ. "Employment and choice-making for adults with intellectual disability, autism, and down syndrome". Research in Developmental Disabilities 65 (2017): 23-34.

Volume 14 Issue 3 September 2017 © All rights reserved by Ambarkova Vesna and Manu Batra. 156