Pacing Induced Cardiomyopathy: A Clinical Problem for Further Research

Essam Mahfouz*

Professor of Cardiology, Mansoura University, Egypt

*Corresponding Author: Essam Mahfouz, Professor of Cardiology, Mansoura University, Egypt.

Received: May 13, 2019; Published: June 19, 2019

Keywords: Right Ventricular Pacing; Cardiomyopathy; Pacing Induced Cardiomyopathy

Since its first implantation in 1958 by Senning and Elmqvist, permanent pacemaker (PPM) become established as an effective treatment of both bradycardias and tachycardias [1].

Pacing induced cardiomyopathy (PiCM) is new term used to describe the left ventricular dysfunction that complicate right ventricular pacing in patient with PPM. This may be related to the abnormal electrical and mechanical activation pattern of the ventricles (or ventricular dyssynchrony) caused by RV apical pacing [2,3]. Right ventricular apical pacing can induce both interventricular dyssynchrony (between the RV and the LV), as well as intraventricular dyssynchrony (within the LV) [3].

Pacing induced cardiomyopathy was defined as new-onset LV systolic dysfunction (LVEF < 50% on follow-up echocardiography) along with either (i) $a \ge 10\%$ decrease in LVEF, or (ii) new-onset regional wall motion abnormality unrelated to coronary artery disease with no other identifiable causes of LV dysfunction [4,5].

The incidence of PiCM varied in previous studies, ranging from 9% to 26% depending on the definition of PiCM and follow-up duration [4].

Several predisposing risk factors of PiCM have been reported, including pre-existing LV systolic dysfunction, RV apical pacing, prolonged paced QRS duration, and higher RV pacing percentage [6-8]. Other factors include age, male sex, history of atrial fibrillation, native QRS duration, LBBB and corrected QT interval of paced beats are also considered as PiCM risk factors [4,8,9-14].

The pathophysiology of PiCM is not fully elucidated but the interplay of many factors including electrical and mechanical dyssynchrony, ventricular systolic and diastolic dysfunction and remodeling, development of mitral and tricuspid regurge, altered myocardial strain, perfusion and energetics and neurohormonal activation (Figure 1). Also, individual and genetic factors, RV pacing site, and concomitant factors with negative effect on contractile functions have added role in this situation [10,11]. The percentage of patients in whom RV apical pacing results in an LV systolic dyssynchrony detectable with echocardiographic methods has been reported to be around 50% [11].

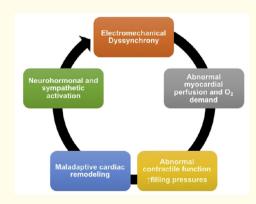

Figure 1: Mechanisms of pacing induced cardiomyopathy [14].

Citation: Essam Mahfouz. "Pacing Induced Cardiomyopathy: A Clinical Problem for Further Research". EC Cardiology 6.7 (2019): 598-600.

Regarding the clinical presentation of PiCM it is variable from asymptomatic LV dysfunction to frank presentation of congestive heart failure and the diagnosis of the condition depends on the echocardiographic follow up of patients with PPM for early detection of this disorder to initiate the proper management.

Patients with permanent pacemaker who developed PiCM had poor outcome when compared to patient without this complication with more development of HF, more HF hospitalization and more all cause and cardiovascular mortality [8].

The management of PiCM involve in addition to treatment of HF the upgrade to cardiac resynchronization therapy (CRT) that proved effective in correction of ventricular dyssynchrony, cardiac functional capacity, New York heart Association NYHA class, LV hemodynamics and ventricular remodeling [11]. Also, changing of RV pacing site, use of His bundle pacing and algorithms to minimize unnecessary ventricular pacing, are another options for prevention and treatment of PiCM [12,13].

Several strategies have been proposed to prevent the development of PICM. The first strategy was the use of high septal pacing rather than RV apical pacing however, this strategy failed to prevent PiCM in randomized trial [15]. A second strategy is to use device-based algorithms that minimize ventricular pacing but also this strategy showed no benefit in a metanalysis of Shurrab., *et al* [16]. A third strategy is to implant a cardiac resynchronization (CRT) therapy device from the onset that show some benefit in BLOCK-HF trial [17] but with more economic and technical burden. The fourth strategy appears to be the most promising, namely, to implant these patients with a His-bundle pacemaker system that improved ventricular dyssynchrony and remodeling in patient with PiCM [14].

Conflict of Interest

None.

Funding

None.

Bibliography

- Larsson B., et al. "Lessons from the first patient with an implanted pacemaker: 1958-2001". Pacing and Clinical Electrophysiology 26.1 (2003): 114-124.
- 2. Prinzen FW and Peschar M. "Relation between the pacing induced sequence of activation and left ventricular pump function in animals". *Pacing and Clinical Electrophysiology* 25.4 (2002): 484-498.
- 3. Tops LF., *et al.* "Right ventricular pacing can induce ventricular dyssynchrony in patients with atrial fibrillation after atrioventricular node ablation". *Journal of the American College of Cardiology* 48.8 (2006): 1642-1648.
- Khurshid S., et al. "Incidence and predictors of right ventricular pacing-induced cardiomyopathy". Heart Rhythm 11.9 (2014): 1619-1625.
- 5. Sarvari SI., *et al.* "Left ventricular dysfunction is related to the presence and extent of a septal flash in patients with right ventricular pacing". *Europace* 19.2 (2017): 289-296.
- 6. Zhang XH., *et al.* "New-onset heart failure after permanent right ventricular apical pacing in patients with acquired high-grade atrioventricular block and normal left ventricular function". *Journal of Cardiovascular Electrophysiology* 19.2 (2008): 136-141.
- Kim JH., et al. "Major determinant of the occurrence of pacing-induced cardiomyopathy in complete atrioventricular block: a multicentre, retrospective analysis over a 15-year period in South Korea". BMJ Open 8.2 (2018): e019048.
- 8. Cho SW., *et al.* "Clinical features, predictors, and long-term prognosis of pacing-induced cardiomyopathy". *European Journal of Heart Failure* 21.5 (2019): 643-651.
- 9. Cho EJ., *et al.* "Paced QT interval as a risk factor for new-onset left ventricular systolic dysfunction and cardiac death after permanent pacemaker implantation". *International Journal of Cardiology* 203 (2016): 158-163.

599

- 10. Giuseppe Boriani G., *et al.* "Cardiomyopathy associated with long-term right ventricular pacing: an intriguing clinical issue". *European Journal of Heart Failure* 21.5 (2019): 652-654.
- 11. Tops LF., *et al.* "The Effects of Right Ventricular Apical Pacing on Ventricular Function and Dyssynchrony: Implications for Therapy". *Journal of the American College of Cardiology* 54.9 (2009): 764-776.
- 12. Boriani G., *et al.* "Atrial antitachycardia pacing and managed ventricular pacing in bradycardia patients with paroxysmal or persistent atrial tachyarrhythmias: the MINERVA randomized multicentre international trial". *European Heart Journal* 35.35 (2014): 2352-2362.
- 13. Vijayaraman P., et al. "The continued search for physiological pacing: where are we now?" Journal of the American College of Cardiology 69.25 (2017): 3099-3114.
- 14. Merchant FM and Mittal S. "Pacing-induced cardiomyopathy". Cardiac Electrophysiology Clinics 10.3 (2018): 437-445.
- 15. Kaye GC., *et al.* "Effect of right ventricular pacing lead site on left ventricular function in patients with high grade atrioventricular block: results of the Protect-Pace study". *European Heart Journal* 36.14 (2015): 856-862.
- 16. Shurrab M., *et al.* "Reduction in unnecessary ventricular pacing fails to affect hard clinical outcomes in patients with preserved left ventricular function: a meta-analysis". *Europace* 19.2 (2017): 282-288.
- 17. Curtis AB., *et al.* "Biventricular pacing for atrioventricular block and systolic dysfunction". *New England Journal of Medicine* 368.17 (2013): 1585-1593.

Volume 6 Issue 7 July 2019 ©All rights reserved by Essam Mahfouz.