

# Two Extinct Valves in One Patient Survived for 35 Years: A Case Report

# Mahmoud Abdelnaby1\*, Abdallah Almaghraby2 and Yehia Saleh2

<sup>1</sup>Cardiology and Angiology Unit, Clinical and Experimental Internal Medicine Department, Medical Research Institute, Alexandria University, Egypt

<sup>2</sup>Department of Cardiology, Alexandria University, Egypt

\*Corresponding Author: Mahmoud Abdelnaby, Cardiology and Angiology Unit, Clinical and Experimental Internal Medicine Department, Medical Research Institute, Alexandria University, Egypt.

Received: January 28, 2018; Published: February 21, 2018

### **Abstract**

Numerous reports stated the long durability of both caged-ball and tilting disc valves even years after surgery with or without a significant structural damage. We report a female patient with history of double valve replacement 35 years ago for rheumatic heart disease with a well-functioning both caged-ball valve aortic valve and tilting disc mitral valve prosthesis.

Keywords: Rheumatic Heart Disease; Caged-Ball Valve; Tilting Disc Valve

### Introduction

For patients with severe and symptomatic valvular heart disease, valve replacement surgeries improve morbidity and mortality outcomes [1]. Extended durability of mechanical heart valves has been documented for many years [2].

## **Case Report**

A-55-years old female patient with a history of double valve replacement 35 years ago for treatment of rheumatic heart disease. She wasn't compliant on medical treatment including anticoagulation with infrequent follow-up on the international normalized ratio (INR). She presented to our medical facility with atrial fibrillation with rapid ventricular response. She was admitted, rate control and anticoagulation were initiated. A transthoracic echocardiography (TTE) revealed a well-functioning stable titling disc mitral valve prosthesis and a caged-ball aortic valve prosthesis with no stenosis, or regurgitation and no paravalvular leak and preserved left ventricular systolic function. Cine fluoroscopic images of the aortic valve showed normal ball movements toward the cage in diastole and closure in systole while cine fluoroscopic images of mitral valve revealed a normal motion of a tilting disc valve. The patient was discharged from the hospital after reaching target INR on proper rate control and warfarin.

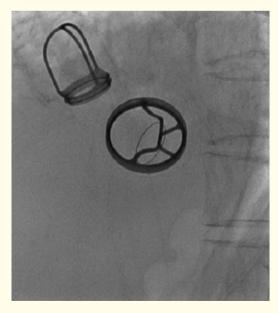

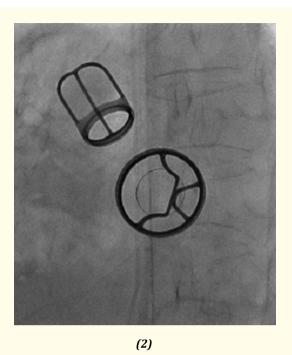

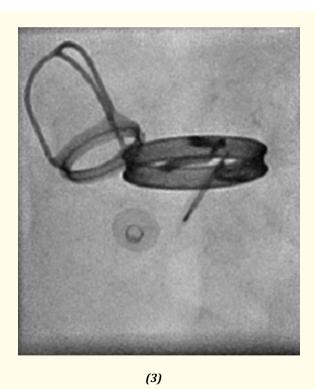

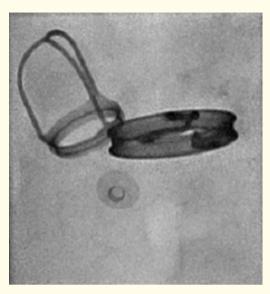

(4)

**Figure 1-4:** Fluoroscopic views of well-functioning ball and cage prosthetic aortic valve and a tilting disc prosthetic mitral valve.

### **Discussion and Conclusion**

Several case reports [3-5] reported the long durability of both caged-ball and tilting disc valves even years after surgery without any structural damage. Proper anticoagulation is mandatory to prevent valve thrombosis or hemorrhagic complications which are considered the main issue of prosthetic valves.

#### Disclosure

No conflict of interest.

# **Bibliography**

- 1. Tillquist MN and Maddox TM. "Cardiac crossroads: deciding between mechanical or bioprosthetic heart valve replacement". *Patient Preference and Adherence* 5 (2011): 91-99.
- 2. Ata Y., et al. "Extended Durability of a Cloth-Covered Star-Edwards Caged Ball Prosthesis in Aortic Position". *Case Reports in Medicine* (2009).
- 3. Goshima M., *et al.* "Reoperation for a Starr-Edwards ball valve prosthesis implanted in mitral position 31 years ago". *Kyobu Geka: The Japanese Journal of Thoracic Surgery* 56.7 (2003): 535-540.
- 4. Ozkokeli M., *et al.* "Thirty-seven-year durability of a Starr-Edwards aortic prosthesis: case report and brief review of the literature". *Texas Heart Institute Journal* 32.1 (2005): 99-101.
- 5. Lazaros G., et al. "Thirty one-year durability of a Starr-Edwards aortic prosthesis". *The Journal of Cardiovascular Surgery* 39.5 (1998): 659-662.

# Volume 5 Issue 3 March 2018

© All rights reserved by Mahmoud Abdelnaby., et al.