

Urethral Melanoma: A Rare Neoplasm of the Urinary Tract

Tetou Mohamed^{1*}, Tudor Coroi², Ameur Ahmed¹ and Haydar Majd²

¹Department of Urology, Military Hospital Mohammed V, Rabat, Morocco ²Intercommunal Hospital Center, Alençon-Mamers, France

*Corresponding Author: Tetou Mohamed, Department of Urology, Military Hospital Mohammed V, Rabat, Morocco.

Received: May 06, 2020; Published: June 29, 2020

Abstract

Urethral meat ectropion with tumor appearance accompanied with an hemorrhagic suffusion in 70 years old lady and a heavy morbidity (post encephalitic cerebral anoxia). Under spinal anesthesia, she benefited from a surgical exerese. The histological study with immunohistochemistry (positivity of antibodies anti SOX-10, with negativity of antibody anti cytokeratin and of the antibody anti GATA-3) objectifies an achromic urethral melanoma with positive margins. The clinical extension result and the CT scan result haven't revealed any secondary location. Because of the general condition of the patient and her desire, the therapeutic complement was out of any chirurgical resource, the same applies to the immunotherapy due to the lack of the genetic mutations on the genes: BRAF, NRAS, c-KIT. Consequently, a sample supervision was adopted.

Keywords: Melanoma Urethral; Urethral Caruncle; Urinary Tract

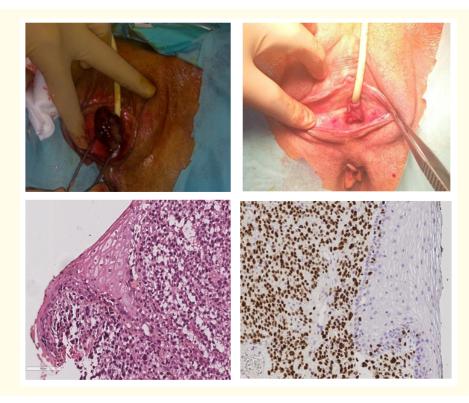

It is a rare disease, very aggressive and have an unfavorable prognosis [1]. It's frequent in the Caucasian region with a female predominance, with a peak age 65 years. It's often revealed by non-specific symptoms include vagina bleeding, palpable urethral mass, dysuria, hematuria and obstructive voiding symptoms [1].

Citation: Tetou Mohamed., *et al.* "Urethral Melanoma: A Rare Neoplasm of the Urinary Tract". *EC Clinical and Medical Case Reports* 3.7 (2020): 125-126.

The typical form is often a postmenopausal woman, with a red, soft and painless polyp which is prolapsed from the urethral meatus [2]. It's often reaches the distal third of the urethra. It can be amelanotic, and it may be clinically confused with an urethral caruncle, which can simulate an urethral melanoma with a purple's or black's appearance [3].

Early diagnosis of urethral melanoma is an important factor prognostic. Delayed or misdiagnosis means to a poor prognosis [4]. Therefore, once the diagnosis of urethral melanoma is suspected, irregular lesion, increased the size, inguinal lymphadenopathy or resistance to a local topical, it is necessary to carry out an excision's biopsy for an early diagnosis [2].

Bibliography

- 1. El-Safadi S., *et al.* "Primary malignant melanoma of the urethra: a systematic analysis of the current literature". *Archives of Gynecology and Obstetrics* 289.5 (2014): 935-943.
- 2. Ricky LM. "Urethral Caruncle". In: Eckler K, ed. Uptodate (2015).
- 3. Kawaguchi N., *et al.* "Primary malignant melanoma of the female urethra: a rare case of cytological observation". *Pathology Discovery* 2.5 (2014).
- 4. Cho ST., et al. "Primary malignant melanoma of the female urethra". Korean Journal of Urology 53.3 (2012): 206-208.

Volume 3 Issue 7 July 2020 © All rights reserved by Tetou Mohamed., *et al*. 126